

Cyclospora cayetanensis

Basic guidelines

- A. Multiple stool samples (at least 3) should be tested before a negative result is reported.
- B. To maximize recovery of oocysts, stool samples in formalin should be concentrated prior to microscopic examination (e.g., 10 min at 500 × g when using the formalin-ethyl acetate concentration procedure).
- C. Choice of diagnostic techniques depends on available equipment and reagents, experience, and considerations of time and cost.

1. Wet mount

In bright-field microscopy using differential interference contrast (DIC), oocysts appear as refractile spheres (8 to 10 µm) with a distinct oocyst wall, but may be confused with other objects.

Under UV fluorescence, the oocyst wall autofluoresces. An intense blue fluorescence is obtained with the preferred UV excitation filter set (330 to 365 nm). If this filter set is not available, a less intense green fluorescence can be obtained with blue excitation (450 to 490 nm). Other objects, however, can autofluoresce.

Utilization of both DIC and autofluorescence is an efficient and reliable approach for identification of this coccidian (objects found by autofluorescence are checked by examination under DIC and vice versa). However, it requires a fluorescence microscope and does not provide a stained slide which can be archived.



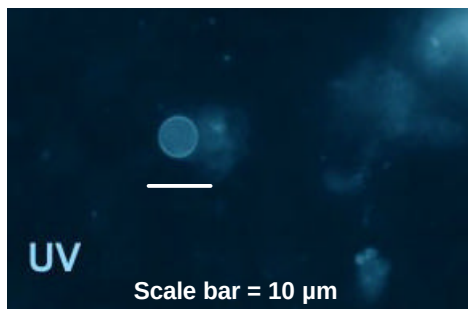

Key points for laboratory diagnosis of cyclosporiasis

2. Modified acid-fast stain

A blue-green background, or contrasting counterstain, of fecal debris allows the oocysts to stand out. The oocysts are variably stained: some will stain light pink to deep purple, while others may be unstained. The oocysts (8 to 10 μm) may not be perfectly round; some may appear collapsed or distorted on one side. They may contain granules and/or have a wrinkled oocyst wall appearance (characteristics that distinguish oocysts from acid-fast artifacts). This staining method is the easiest and most practical, and provides a stained slide that can be archived. Misdiagnosis can result, however, due to the variability in staining and confusion with artifacts.



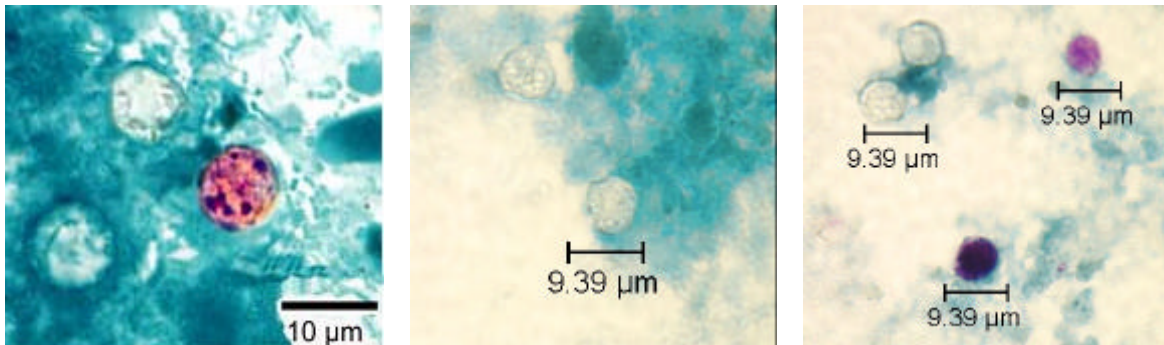

Cyclospora cayetanensis oocysts stained with modified acid-fast technique.

3. Safranin stain

Oocysts stain uniformly, red to reddish-orange. This uniform staining decreases the risk of misdiagnosis. However, this technique requires heating, therefore additional equipment is necessary (e.g., microwave oven).



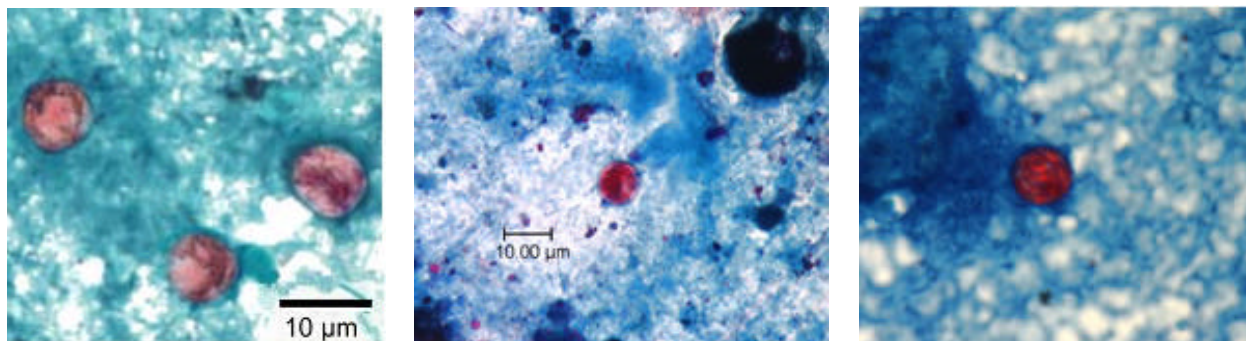

Cyclospora cayetanensis oocysts stained with the safranin stain technique

4. Trichrome stain

Oocysts may be detected, but should **not** be confirmed, by this method. Because trichrome stain is the routine staining technique for stool specimens in most laboratories, laboratorians should be familiar with the appearance of *Cyclospora* stained with trichrome in order to detect oocysts during routine examinations. However, this staining method is inadequate for definitive diagnosis because all oocysts will appear unstained. Oocysts appear as clear, round, and somewhat wrinkled spheres (8 to 10 μm). The diagnostic techniques listed above should be used to confirm *Cyclospora* when the presence of this coccidian is suspected in a trichrome stained smear.